What is the best diagnosis?

- A. Spitz nevus
- B. Blue nevus
- C. Congenital nevus
- D. Pigmented basal cell carcinoma
- E. Pigmented seborrheic keratosis

Spitz nevus

Pearls



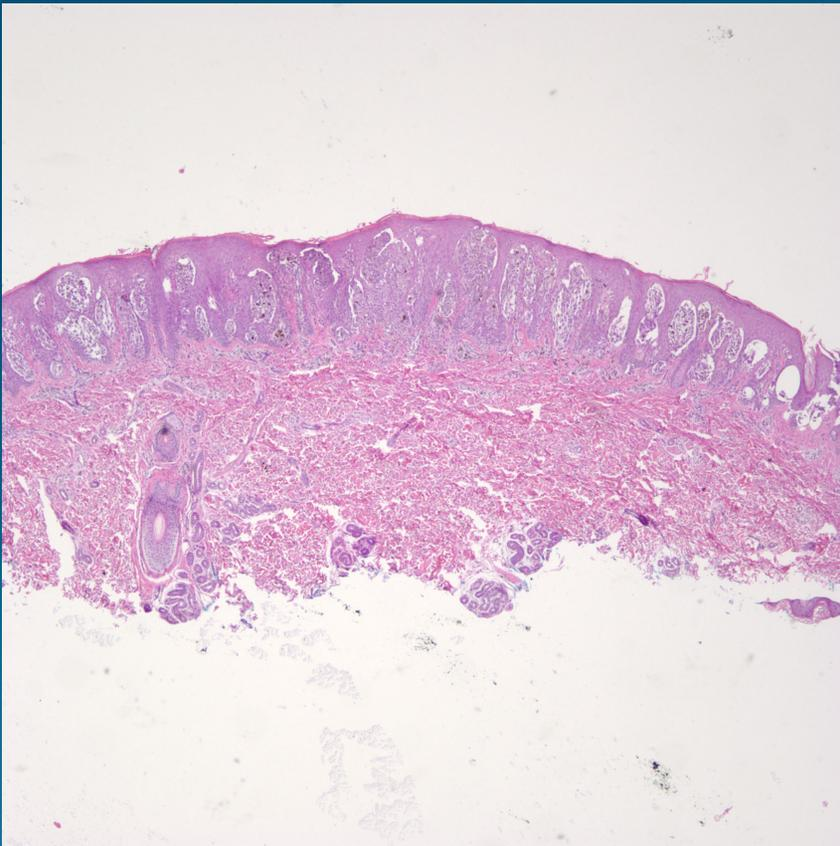

- Symmetric proliferation of epithelioid and spindled melanocytes
- Sharp peripheral circumscription of melanocytes
- Vertically oriented melanocytic nests often with clefting above the nests
- Kamino bodies variable